

## **INTRODUCTION & OBJECTIVES**

Prostate cancer (PCa) lacks a reliable diagnostic imaging technique as conventional ultrasound has poor sensitivity and MRI demonstrates significant inter-reader variability and may not be able to see smaller aggressive lesions. MRI also adds additional costs, procedural complexity, and has a significant learning curve.

High resolution micro-ultrasound, a novel modality with 70 micron resolution, allows visualization of the prostate in real time and can be used to perform targeted biopsies of suspicious lesions in a simple, cost and time-effective manner. The **PRI-MUS**<sup>™</sup> (prostate risk identification using micro-ultrasound) protocol<sup>1</sup> was used to assess micro-ultrasound images, while **PI-RADS<sup>™</sup>** v2 was used for mpMRI.

### **METHODS:**

To compare the diagnostic accuracy of Micro-Ultrasound and mpMRI in detecting clinically significant prostate cancer:

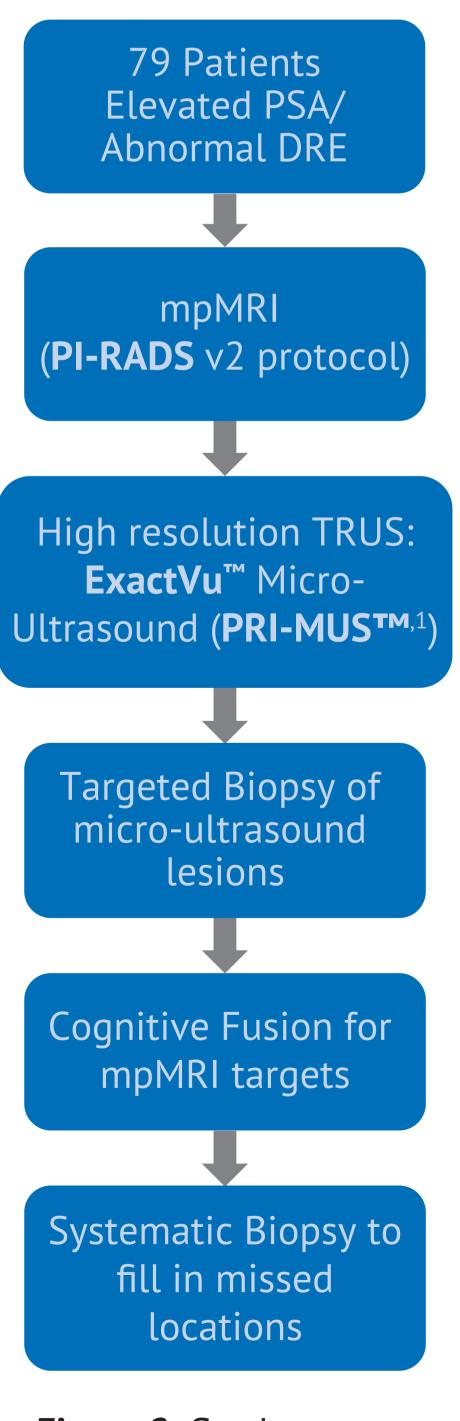

*Figure 2:* Study set-up

- then biopsied using micro-ultrasound (**ExactVu**<sup>™</sup>, Exact Imaging)
- recorded
- compared

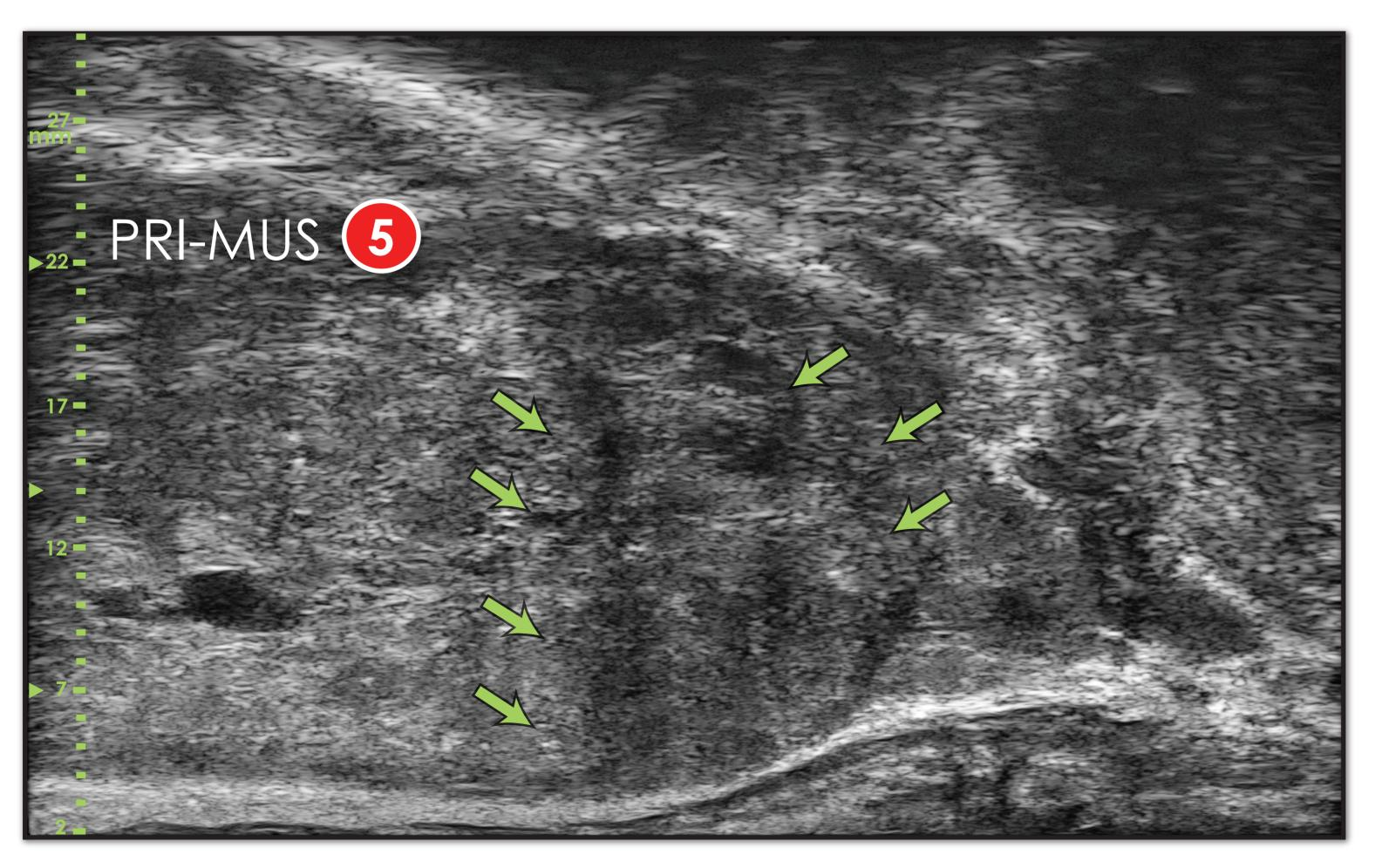

## Initial Results Comparing 29 MHz Micro-Ultrasound with Multi-Parametric MRI for Targeted **Prostate Biopsy: Relative Sensitivity to Clinically Significant Prostate Cancer** EXA(+)Astobieta A, Sanchez A, De la Cruz I, Pereira JG, Gamarra M, Urdaneta F, Mora G, Ibarluzea G. Urología Clínica, IMQ, Bilbao, Spain IMAGING

• 79 patients presenting for prostate biopsy were imaged with mpMRI and

• mpMRI targets were blinded until micro-ultrasound lesions had been

Sensitivity of each modality to clinically significant cancer (G7+) was

*Figure 3:* Micro-ultrasound image of a patient which was assigned a **PRI-MUS 5** score (significant target with irregular shadowing). This core was shown to be positive on Pathology (GS 7). MRI missed this target assigning it a **PI-RADS 2** score (not suspicious).

*Figure 1:* Comparison of MRI (*left*) and Micro-Ultrasound (*right*) workflows

	Pathology	<b>Micro-Ultrasound</b>	MRI	
Zone	Gleason Sum ≥7	PRI-MUS ≥3	PI-RADS ≥3	
Patient	Gleason Sum ≥7	≥1 True Positive Zone	≥1 True Positive Zone	

*Table 1:* Criteria for true positives for Pathology, Micro-Ultrasound and mpMRI

	N=144 (PCa)	NPV	PPV	Sensitivity	Specificity
Micro-Ultrasound	117	93%	19%	82%	40%
mpMRI	43	88%	36%	30%	91%

Table 2: Zone-level results showing the positive predictive values (PPV) of Micro-Ultrasound and mpMRI are comparable, whereas the sensitivity of Micro-Ultrasound is higher than mpMRI, as is the negative predictive value (NPV).

	N=41 (PCa)	NPV	PPV	Sensitivity	Specificity
Micro-Ultrasound	40	0%	51%	98%	0%
mpMRI	28	43%	59%	68%	26%

*Table 3:* Patient-level Results where the PPV and sensitivity of Micro-Ultrasound are higher than mpMRI. At least one zone of each patient was considered **PRI-MUS**  $\geq$  3, resulting in 0% NPV and specificity for the patient-level results. Targeting one sample per patient may reduce the effectiveness of the technique for avoiding biopsy, but is acceptable in the context of standard systematic biopsy.

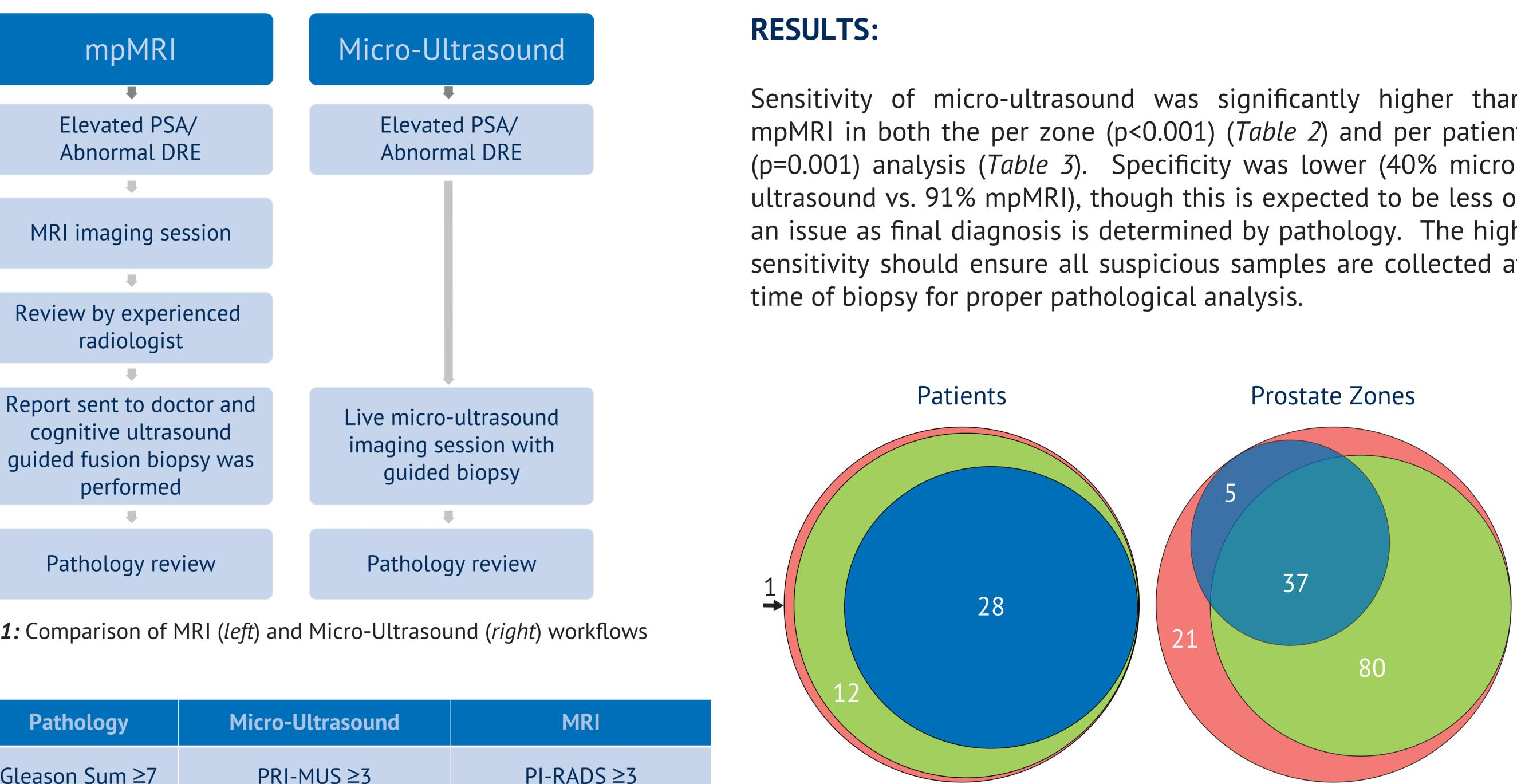

Sensitivity of micro-ultrasound was significantly higher than mpMRI in both the per zone (p<0.001) (*Table 2*) and per patient (p=0.001) analysis (Table 3). Specificity was lower (40% microultrasound vs. 91% mpMRI), though this is expected to be less of an issue as final diagnosis is determined by pathology. The high sensitivity should ensure all suspicious samples are collected at

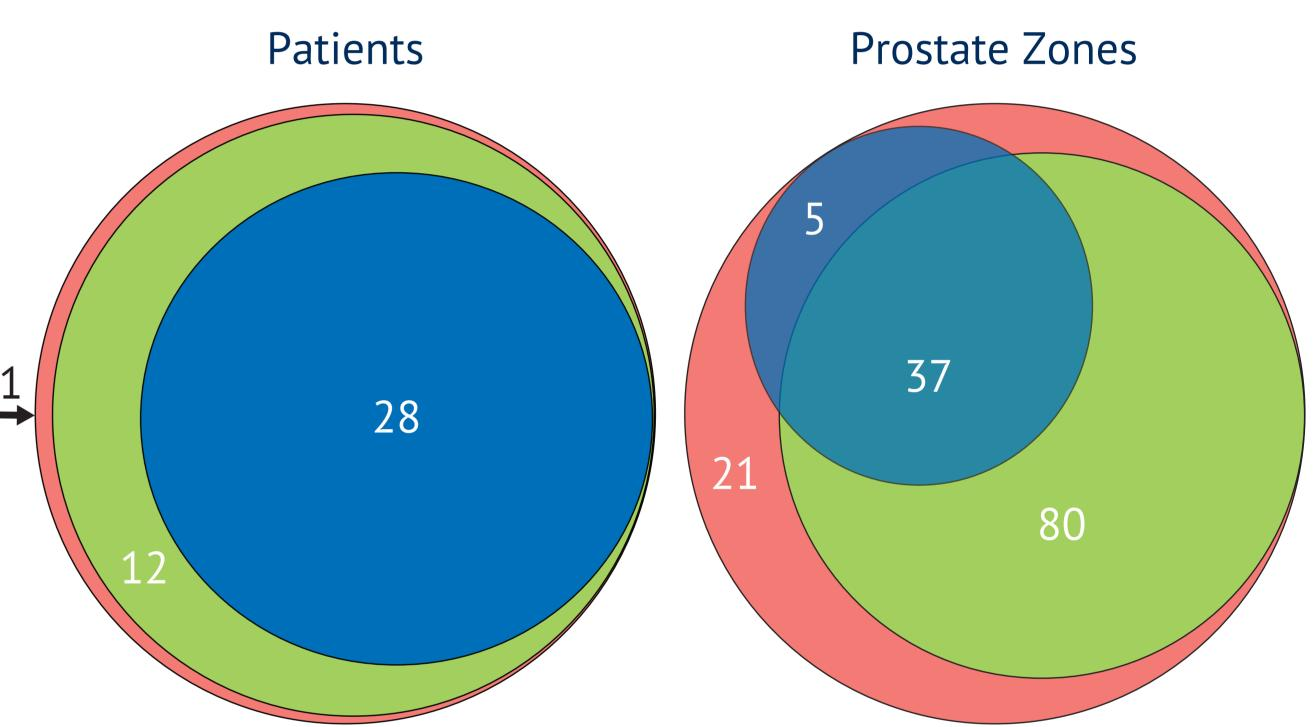

*Figure 4:* Comparison of **PRI-MUS** and **PI-RADS** performance on samples positive for significant cancer

- Clinically significant cancer according to biopsy pathology
- **PRI-MUS** score 3 or above (micro-ultrasound)
- **PI-RADS** score 3 or above (mpMRI)

# **CONCLUSIONS:**

 Micro-ultrasound shows promising relative sensitivity and NPV for detecting clinically significant prostate cancer when compared to mpMRI

• The small sample size and retrospective nature of this work prevents a definite conclusion from being drawn; larger studies are warranted